# Demodex Blepharitis

A CLINICAL HANDBOOK

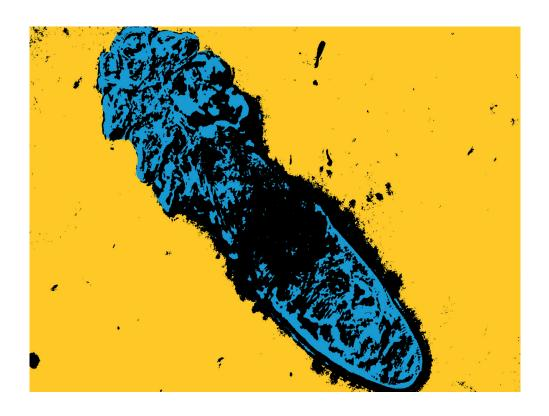



## PREFACE

Teifi James DO FBCLA FRCP FRCOphth Consultant Ophthalmologist Honorary Professor, Cardiff University

This practical guide has been designed to support all eye care professionals in their real-world management of patients suffering with this often under-diagnosed and under-managed condition, *Demodex* blepharitis.

It is over 120 years since *Demodex* was first associated with blepharitis, and despite *Demodex* being the most common ectoparasite in humans, we still have much to understand about the precise role this organism plays in pathogenesis of ocular conditions. It seems to be about overgrowth of *Demodex* populations in follicles and Meibomian glands, with associated risk factors such as age and general health.

What is clear to eye care professionals today, is that there appears to be a subset of patients who present with blepharitis that is unresponsive to conventional therapies; where *Demodex* mites are present, and when you treat with specific treatments to reduce the infestation, symptoms improve considerably.

So, it seems that all blepharitis is not the same...

This clinical handbook has been designed to provide a quick reference guide for ophthalmologists and optometrists, to assist in their daily management of patients with *Demodex* blepharitis.

### ABBREVIATIONS

CD

Cylindrical Dandruff

**IVCM** 

In Vivo Confocal Microscopy

**LET** 

**Lateral Eyelash Traction** 

**OSDI** 

Ocular Surface Disease Index

**T40** 

Terpinen-4-Ol

**TOSS** 

**Total Ocular Symptom Score** 

TTO

Tea Tree Oil

## CONTENT

Introduction to Demodex	06
Diagnosing Demodex Blepharitis	09
2.1 Risk Factors	10
2.2 Symptoms	11
2.3 Looking for Signs	11
2.4 Diagnostic Techniques	14
2.5 Step by Step Routine for Diagnosis	16
Topical Treatment for <i>Demodex</i> Blepharitis	17
References	23

# ① 1 Introduction to Demodex

#### WHAT ARE DEMODEX?

Demodex are tiny mites that live in or near the lash follicles and sebaceous glands of mammals. In classification terms they are Arthropods, members of the Arachnida (spider) class and Acari subclass.

Demodex in humans are classified into two distinct species: Demodex folliculorum and Demodex brevis<sup>1</sup>. In the eyelids, D. folliculorum are found in eyelash follicles, and D. brevis burrows deep into sebaceous glands and meibomian glands (Figure 1).

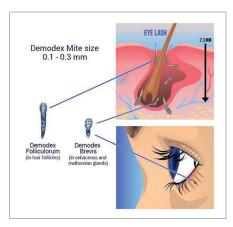

Figure 1 Demodex species around the eye (reproduced by kind permission of David Crystal)

#### HOW MANY PEOPLE HAVE DEMODEX IN THEIR EYELIDS?

The short answer is most of us...but not all of us have enough to cause a clinical problem as a result (*Figure 2*). Almost 2/3 of us would seem to have *D. folliculorum* in hair follicles within our skin, and almost a 1/4 will have *D. brevis* in the skin's sebaceous glands<sup>2</sup>. Prevalence appears to increase with age; by the time we are in our 70s, 95-100% of us will exhibit skin *Demodex*<sup>3,4</sup>.

But what about the eyelids? Clearly, *Demodex* on the face are able to migrate during darkness and this seems to be reflected in similar values for prevalence, which again appear to increase with age<sup>5-8</sup>. Amongst people with blepharitis the prevalence of *Demodex* from eyelash sampling is reported to be between 54% and 70%<sup>7</sup>.

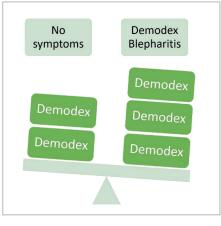

Figure 2 Over-infestation in some people appears to cause symptoms

#### How many *Demodex* is too many?

Think of them as 'opportunistic pathogens' that proliferate when the environment is favourable<sup>4</sup>.

#### How do you get *Demodex* in the first place?

We are not born with them, but they are acquired soon after from close skin contact with adults<sup>9,10</sup>.

The use of the term 'Demodex blepharitis' is reserved for where the infestation with D. folliculorum and/or D. brevis is thought to be implicated in the pathogenesis and subsequent management of anterior and posterior blepharitis<sup>11</sup>.

#### WHAT DO DEMODEX DO ALL DAY (AND NIGHT)?

They eat Demodex mites feed on sebum and skin cells that accumulate around the lid margin, and possibly the keratin for their exoskeleton<sup>12</sup>. They probably also feed on the skin commensal bacteria around the lashes<sup>13</sup>.

They move Demodex move slowly at 8-16mm/hr, and are more mobile in the dark; bright lights seem to make them recede into follicles<sup>3,9</sup>, which is relevant to detection techniques (see Chapter 2).

They reproduce At night the adult mites mate on the lid margins, then the female lays 10-12 eggs in the follicles or sebaceous glands<sup>13</sup>.

The life cycle is between 14 and 18 days from egg through larval and nymph stages, followed by 5 days as an adult mite. This life cycle of around 21 days is relevant to topical treatment regimens (see Chapter 3). When mites die they simply decompose within the follicles or glands, and away from their host, their survival is severely limited, particularly in dry conditions<sup>14</sup>.

#### Are they friend or foe?

Sometimes called 'commensal' or 'symbiotic', but sometimes called a 'parasite' – it depends whether harm is being done to the human host.

# Diagnosing Demodex Blepharitis

#### Diagnosing Demodex blepharitis step by step

Assess patient risk factors

• Age, sex, contact lens wear, history of chalazia, diabetes, living conditions, immunity problems

PAST MEDICA

Alterior Council

Contact lens wear, history of chalazia, diabetes, living conditions, immunity problems

Identify key symptoms

• Unresolved persistent blepharitis
• Lid margin itching
• Symptoms questionnaires





#### **RISK FACTORS**

The high prevalence of *Demodex* would suggest that most patients in ophthalmology and optometry will have them, but do not suffer ill-effects.

Risk factors for Demodex blepharitis:

- Increasing age<sup>5,7,15,16</sup>
- Male sex<sup>2,17,18</sup>
- Contact lens wear<sup>19,20</sup>
- People with chalazia<sup>21-25</sup>
- Diabetes<sup>26</sup>
- Poor and/or crowded living conditions<sup>4,6</sup>
- Where local or systemic immunity is compromised by medication, malnutrition or illness<sup>4,27,28</sup>
- Pre-existing conditions such as rosacea, acne, eczema, oily skin where mite numbers will be higher on skin generally<sup>13</sup>

#### **SYMPTOMS**

There is a strong correlation between the number of *Demodex* and the severity of general ocular discomfort<sup>5</sup>. Symptoms are similar to those of blepharitis related to other causes (seborrhoea, staphylococcal overload), and whilst there is limited evidence relating symptoms specifically to *Demodex* blepharitis, clinicians generally agree that there are two significant complaints to listen out for:

- a chronic history of blepharitis that has been unresponsive to standard treatments,
- moderate/severe itching localised to the lid margin area (Figure 3).



LISTEN for patients who complain of itching specific to the lid margin area

Figure 3 Eyelid margin scratching

#### Scoring symptoms in Demodex blepharitis

A correlation between Ocular Surface Disease Index (OSDI) scores and *Demodex* mite numbers on epilated lashes has been observed<sup>5</sup>, but there are few questionnaires that have been specifically designed or validated for *Demodex* blepharitis symptoms. One potentially useful questionnaire is included in Appendix 1.

#### LOOKING FOR SIGNS

Given the size of these mites, they are invisible to the naked eye, and magnification of at least 25x is required: magnification of 40x on the slit lamp is ideal, but it can still be challenging to see them. However, there are some characteristic signs that *Demodex* may be present which are easier to spot.

- Cylindrical Dandruff or CD A KEY SIGN<sup>15,29,30,31</sup>
- 'Pouting' around lash follicles
- Telangiectasia,
- Swollen lid margins
- Madarosis

#### How to differentiate between types of blepharitis?

STAPHYLOCOCCAL BLEPHARITIS	SEBORRHEIC BLEPHARITIS	DEMODEX BLEPHARITIS
Scaly, dry crusts	Greasy, oily crusts	Cylindrical Dandruff (CD)
Skin usually clear	Look for seborrheic dermatitis Flaky skin in eyebrows & scalp	Look for Rosacea
Eventual loss, misdirection of lashes	Lash loss is rare	Lash loss more likely
Typically in slightly younger patients	Tend to be older patients	Prevalence increases dramatically with age
Significant inflammation on lid margins	Less inflammation	Minimal inflammation on margins
Can be associated with Hordeola and conjunctivitis	Crusts more adherent to lashes than lid margin	Dandruff stay around lash base
Responds to lid hygiene	Responds to lid hygiene	Often unresponsive to standard lid hygiene
Manage with lid hygiene +/- antibiotic treatment	Manage with lid hygiene +/- steroids	Manage with Tea Tree Oil (TTO) lid wipes

Table 1 Adapted, with kind permission of Sarah Farrant

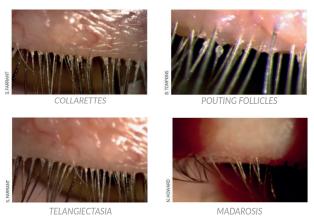

Figure 4 Classical signs of Demodex infestation

TOP TIP: 40x magnification is ideal for spotting Demodex tails

#### Collarettes, cylindrical dandruff and crusts - What's the difference?

These terms tend to be used in an interchangeable fashion, yet there are useful differences to observe.

The typical debris around the eyelashes in classic anterior blepharitis are off-white flaky or yellowish greasy 'crusts' (*Figure 5 top*). These can be located along the length of the lash itself or even speared by it, but tend to grow out as the lash grows. Some clinicians use the term 'collarettes' to describe these 'crusts' attributed to blepharitis that is staphylococcal or seborrheic in nature.

In *Demodex* infestation, it is thought that the mite's claws generate follicular debris<sup>29</sup> which collects at the root of the lashes and envelops the base of the lashes on the lid margin, where it tends to remain located, independent of lash growth, in some cases appearing fused with the lid margin epithelium<sup>32</sup>. These are seen as slightly more transparent, gelatinous sleeves – Cylindrical Dandruff (CD) – often with a slight pouting of the follicle (*Figure 5 bottom*). Some clinicians call these collarettes, too; hence the confusion! There is a movement towards encouraging consistency in terminology by referring to this specific form as CD.

It is generally accepted that there is a strong relationship between the presence of CD and presence of *Demodex* in an untreated patient<sup>15,29-31</sup>.

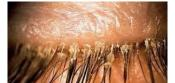

CLASSICAL ANTERIOR BLEPHARITIS CRUSTS

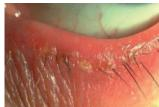

CYLINDRICAL DANDRUFF

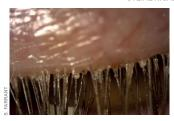



Figure 5 Crusts versus Cylindrical Dandruff

Other signs to watch out for include<sup>34</sup>:

- Misdirected lashes
- Recurrent chalazia

#### **DIAGNOSTIC TECHNIQUES**

There are several ways to confirm the diagnosis of *Demodex* blepharitis, with differing levels of invasiveness (*Table 2*).

TECHNIQUE	Potential discomfort for patient (invasiveness)		Difficulty rating (where 5 is most challenging)	Impact on examination time	Specialist equipment required beyond slit lamp
IDENTIFY CYLINDRICAL DANDRUFF			1	none	no
IDENTIFY MITE TAILS			2	minimal	forceps
LATERAL EYELASH TRACTION (LET)			2	minimal	forceps
LASH ROTATION			3	minimal	forceps
CONFOCAL MICROSCOPY		7	5	significant	yes
LASH EPILATION			4	significant	yes

Table 2 Diagnostic techniques for Demodex blepharitis

After you have identified CD, follow this step by step guide using simple techniques to confirm the diagnosis of *Demodex* blepharitis...

#### 1. Reveal the mite 'tails'

Demodex tails are normally completely hidden from view under CD and collarette crusts. The mites are 'head-first' in the follicle: once the CD is removed, it is possible to see as many as four tails protruding from a single follicle. Once you have identified 'risk factors' in the patient history, signs and symptoms, this is the first thing to do. Using fine forceps and at least 25x magnification at the slit lamp (preferably 40x), gently pull at the CD to slide it down the lash, away from the lid margin (Figure 6). This is easiest using a repetitive short, 'stroking' method.

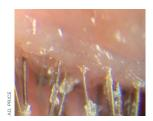

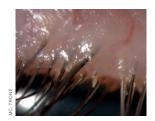

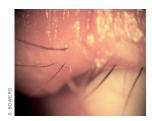

Figure 6 Demodex tails visible from follicle openings, after pulling Cylindrical Dandruff (CD) away from lash base

#### 2. Manipulate the eyelashes

Mites can be buried deep in the follicle, so manipulating the lashes is more effective to confirm their presence. There are two ways to do this:

- LET is a validated technique<sup>33</sup> where you gently pull a lash to one side with fine forceps after CD removal (Figures 7 & 8), using 25-40x magnification at the slit lamp.
- Alternatively you can rotate the lash (Figure 9): Mastrota recommends applying gentle tension and manually rotating the lash slowly with forceps, believing the action of the lash will 'scrape out' Demodex residing deep within the follicle<sup>35</sup>.

The LET technique appears to yield the highest numbers of mites per eyelash when compared to all other techniques (including lash rotation and lash epilation)<sup>33</sup>.

Some clinicians subsequently extract a lash or mite for microscopic examination, depending on local protocols, but it must be remembered that simple lash manipulation techniques have the distinct advantage that no lashes to be sacrificed which is preferable for clinician and patient alike<sup>33</sup>.

TOP TIP: Gentle Lateral Eyelash Traction without epilation seems to be the best way to confirm Demodex<sup>33</sup>



X25 magnification minimum



Patient looks down, blepharitis debris visible



Removing debris from lash base, **X40** magnification

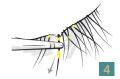

Applying Lateral Eyelash Traction, **X40** magnification

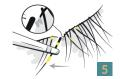

Demodex mite tails emerging from the eyelash orifice, **X40** magnification

Figure 7 The Lateral Eyelash Traction technique



Figure 8 Lateral Evelash Traction (LET)

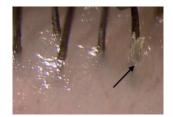

Figure 9 Lash rotation (from Mastrota, 2013) – Note that the tails are more visible after rotation

#### In Vivo Confocal Microscopy (IVCM)

IVCM has shown promise as a useful technique for detection of *Demodex* in eyelids but is technically difficult. In a study where IVCM was compared to traditional epilation, it was efficient and reliable for the diagnosis of eyelid mite infestation, even for detecting low grades of infestation<sup>36</sup>. However, in eyelids, the reflection from the substantia propria makes it more challenging as a technique, leaving it generally limited to research settings at the time of writing (2019). Indeed, one study found that IVCM failed to offer unequivocal evidence of *Demodex* presence, even in known positive cases<sup>33</sup>.

#### Lash epilation

This is the traditional, *ex-vivo* method, where lashes are selected, removed and examined under a light microscope (high magnification 100-200x) for evidence of mites attached to lashes.

#### How many Demodex is too many?

Think of them as 'opportunistic pathogens' that proliferate when the environment is favourable<sup>4</sup>.

#### STEP BY STEP ROUTINE FOR DIAGNOSIS

#### **LISTEN**

be suspicious of *Demodex* in patients with blepharitis who complain of:

- a chronic history of blepharitis that has been unresponsive to standard treatment,
- moderate/severe itching localised to the lid margin area,
- foreign body sensations.

#### LOOK

observe the patient under 25-40x magnification, and look for:

- CD,
- missing or misdirected lashes,
- 'pouting' around lash follicles,
- telangiectasia, swollen lid margins,
- recurrent chalazia.

#### **MANIPULATE**

use fine forceps at the slit lamp to:

- slide the CD down the lash away from the lid margin,
- apply LET to lashes once,
- check a few eyelashes for signs of infestation.

#### Fine forceps are key

03

Topical
Treatment
of Demodex
Blepharitis

Demodex infestation should be specifically treated only in blepharitis resistant to a primary treatment by traditional lid hygiene, and accompanied by a positive identification of *Demodex* mites at the slit lamp.

#### Is total 'extermination' the objective of topical treatments?

Given that *D. folliculorum* and *D. brevis* are commensal organisms under normal conditions, total eradication may not be desirable nor achievable. It is suggested that it is only necessary to reduce the overpopulation of mites and bring it back to 'normal' levels<sup>12,37</sup>.

Consequently, treatments are frequently judged to be effective when symptoms and mite numbers are reduced, but this may not be because the treatment is actually 'killing' mites, per se<sup>37</sup>.

Achieving a balance between tolerance, compliance and efficacy is essential for any successful treatment for long term relief from this condition.

#### Is standard lid hygiene enough?

Standard lid hygiene regimes are the first line of managing blepharitis but may not be sufficient as the first line treatment alone when *Demodex* infestation has been confirmed.

#### Is lid scrubbing useful?

Lid scrubbing or debridement has limited evidence to support its use as a standalone treatment; when used alone it may reduce numbers, but is no more effective than a commercial lid cleanser alone<sup>38</sup>.

The most successful treatment is one that balances effectiveness from the active ingredient with tolerability, such that the patient can adhere to the treatment without risk of adverse or unpleasant sensations.

#### **Topical treatments**

Whilst there is some evidence to support regimens of weekly treatment in the clinic consisting of diluted TTO alongside daily home lid scrubs<sup>39,40</sup>, these are time-consuming for both clinician and patient, and tolerability can be an issue. At the time of writing (2019) no commercial preparations exist to match these regimes, and preparations have to be 'home-made' with a suitable diluent.

Natural TTO actually contains over 100 components, most of which are ineffective against *Demodex* but have the potential to irritate. By isolating only the effective components from the other allergenic and ineffective ingredients, it is possible reduce irritation and the potential for allergic reactions/ chemical injury.

One single component of TTO, called Terpinen-4-OI (T4O) is actually the most potent ingredient within TTO for killing *Demodex* mites, meaning that less can be applied. T4O has a kill time of 12.3 minutes with just a 10% concentration, 32.1 minutes for 5% concentration, and 87.6 minutes for 1% concentration $^{41}$ . *In vitro* anti-demodectic efficacy has been observed to be similar between undiluted TTO and T4O $^{42}$ .

#### How long should a treatment last?

Considering the life cycle of the *Demodex* mite, it is logical to treat for a minimum of one life cycle, and many clinicians advocate two life cycles. In practice this means 4-6 weeks.

#### 4-6 weeks of topical treatment may be necessary

#### Is re-treatment necessary?

Re-infestation after successful treatment may be necessary if favourable conditions persist. In patients with recurrent symptomatic infestations, it may be proposed to maintain a regular lid hygiene with lid wipes impregnated with TTO extract, in relay with gentle micellar cleansing wipes.

#### Maintenance between treatments

Whilst lid hygiene alone may be not sufficient as first line treatment, it should be considered as permanent, ongoing maintenance treatment after the active treatment period for *Demodex* blepharitis. It can be used in relay with 'active' topical therapy, to maintain clean eyelids and reduce the bacterial load on the lids<sup>43</sup>. Switching to a maintenance treatment as soon as symptoms are controlled (or sufficient life cycles have passed) once or twice a day is recommended by experts<sup>31</sup>.

A relay treatment with standard lid hygiene should be maintained after the end of the anti-Demodex treatment

## APPENDIX

The Total Ocular Symptom Score (TOSS) questionnaire. The TOSS is well-accepted for assessing the frequency of four symptoms commonly associated with allergic conjunctivitis: itching, redness, tearing, and swelling. Because symptoms of blepharitis, dry eye, and allergic conjunctivitis share common symptomatic traits, the TOSS questionnaire has been applied in *Demodex*-infested and control patients. In one study, scores for *Demodex* patients exhibited a large difference compared to controls<sup>44</sup>. This TOSS questionnaire has also been adapted for clinical trials (Figure 10).

Have you experienced any of the following in the past week?	All of the time (4)	Most of the time (3)	Half of the time (2)	Some of the time (1)	None of the time (0)
Itchy eyelids					
Eyelid redness					
Red eyes generally					
Swollen (puffy eyes)					
Tearing (eyes watering)					
Crusting around the lashes					
Burning or stinging sensations					
Noticed eyelash loss					

Figure 10 Adapted Total Ocular Symptom Score (TOSS) questionnaire

### REFERENCES IN ORDER OF CITATION IN TEXT

- 1. Chen W, Plewig G. Are Demodex mites principal, conspirator, accomplice, witness or bystander in the cause of rosacea? Am J Clin Dermatol. 2015 Apr;16(2):67-72.
- 2. Tilki E, Zeytun E, Doğan S. Prevalence and Density of Demodex folliculorum and Demodex brevis (Acari: Demodicidae) in Erzincan Province. Turkiye Parazitol Derg. 2017 Jun;41(2):80-86.
- 3. Rather PA, Hassan I. Human Demodex Mite: The Versatile Mite of Dermatological Importance. Indian J Dermatol. 2014 Jan-Feb; 59(1): 60–66.
- 4. Elston CA, Elston DM. Demodex mites. Clin Dermatol. 2014 Nov-Dec;32(6):739-43.
- 5. Lee SH, Chun YS, Kim JH, Kim ES, Kim JC. The relationship between demodex and ocular discomfort. Invest Ophthalmol Vis Sci. 2010 Jun;51(6):2906-11.
- 6. Vargas-Arzola J, Reyes-Velasco L, Segura-Salvador A, Márquez-Navarro A, Díaz-Chiguer DL, Nogueda-Torres B. Prevalence of Demodex mites in eyelashes among people of Oaxaca, Mexico. Acta Microbiol Immunol Hung. 2012 Jun;59(2):257-62.
- 7. Wesolowska M, Knysz B, Reich A, Blazejewska D, Czarnecki M, Gladysz A, Pozowski A, Misiuk-Hojlo M. Prevalence of Demodex spp. in eyelash follicles in different populations. Arch Med Sci. 2014 May 12;10(2):319-24.
- **8.** Kasetsuwan N, Kositphipat K, Busayarat M, Threekhan P, Preativatanyou K, Phumee A, Siriyasatien P. Prevalence of ocular demodicosis among patients at Tertiary Care Center, Bangkok, Thailand. Int J Ophthalmol. 2017 Jan;10(1):122-7.
- **9.** Lacey N, Ní Raghallaigh S, Powell FC. Demodex mites--commensals, parasites or mutualistic organisms? Dermatology. 2011;222(2):128-30.
- 10. Elston DM. Demodex mites: facts and controversies. Clin Dermatol. 2010;28(5):502-4.
- 11. Fromstein SR, Harthan JS, Patel J, Opitz DL. Demodex blepharitis: clinical perspectives. Clin Optom (Auckl). 2018 Jul 4:10:57-63.
- 12. Nicholls SG, Oakley CL, Tan A, Vote BJ. Demodex species in human ocular disease: new clinicopathological aspects. Int Ophthalmol. 2017 Feb;37(1):303-312.
- 13. Lacey N, Kavanagh K, Tseng SC. Under the lash: Demodex mites in human diseases. Biochem (Lond). 2009 Aug 1;31(4):2-6.
- 14. Rusiecka-Ziółkowska J, Nokiel M, Fleischer M. Demodex an old pathogen or a new one? Adv Clin Exp Med. 2014 Mar-Apr;23(2):295-8.
- 15. Kabataş N, Doğan AŞ, Kabataş EU, Acar M, Biçer T, Gürdal C. The Effect of Demodex Infestation on Blepharitis and the Ocular Symptoms. Eye Contact Lens. 2017 Jan;43(1):64-67.
- **16.** Biernat MM, Rusiecka-Ziółkowska J, Piątkowska E, Helemejko I, Biernat P, Gościniak G. Occurrence of Demodex species in patients with blepharitis and in healthy individuals: a 10-year observational study. Jpn J Ophthalmol. 2018 Nov;62(6):628-633.
- 17. Aylesworth R, Vance JC. Demodex folliculorum and Demodex brevis in cutaneous biopsies. J Am Acad Dermatol. 1982 Nov;7(5):583-9.
- **18**. Hu Q, Wang Y. [Investigation on the prevalence of human Demodex among 2,248 medical students in inner Mongolia]. Zhongguo Ji Sheng Chong Xue Yu Ji Sheng Chong Bing Za Zhi. 2001;19(4):239-40.
- 19. Jalbert I, Rejab S. Increased numbers of Demodex in contact lens wearers. Optom Vis Sci. 2015 Jun;92(6):671-8.
- **20.** Tarkowski W, Moneta-Wielgoś J, Młocicki D. Demodex sp. as a Potential Cause of the Abandonment of Soft Contact Lenses by Their Existing Users. Biomed Res Int. 2015;2015:259109.
- 21. Liang L, Ding X, Tseng SC. High prevalence of demodex brevis infestation in chalazia. Am J Ophthalmol. 2014 Feb;157(2):342-348.
- 22. Yam JC, Tang BS, Chan TM, Cheng AC. Ocular demodicidosis as a risk factor of adult recurrent chalazion. Eur J Ophthalmol. 2014 Mar-Apr;24(2):159-63.

- 23. Schear MJ, Milman T, Steiner T, Shih C, Udell IJ, Steiner A. The Association of Demodex with Chalazia: A Histopathologic Study of the Eyelid. Ophthal Plast Reconstr Surg. 2016
- 24. Tarkowski W, Owczyńska M, Błaszczyk-Tyszka A, Młocicki D. Demodex mites as potential etiological factor in chalazion a study in Poland. Acta Parasitol. 2015 Dec;60(4):777-83.
- 25. Luo X, Li J, Chen C, Tseng S, Liang L. Ocular Demodicosis as a Potential Cause of Ocular Surface Inflammation. Cornea. 2017 Nov;36 Suppl 1:S9-S14.
- 26. Yamashita LS, Cariello AJ, Geha NM, Yu MC, Hofling-Lima AL. Demodex folliculorum on the eyelash follicle of diabetic patients. Arg Bras Oftalmol. 2011;74:422-424.
- **27.** Kaya S, Selimoglu MA, Kaya OA, Ozgen U. Prevalence of Demodex folliculorum and Demodex brevis in childhood malnutrition and malignancy. Pediatr Int. 2013 Feb;55(1):85-9.
- **28.** Kulac M, Ciftci IH, Karaca S, Cetinkaya Z. Clinical importance of Demodex folliculorum in patients receiving phototherapy. Int J Dermatol. 2008 Jan;47(1):72-7.
- 29. Coston TO. Demodex Folliculorun blepharitis. Tr. Am. Ophth. Soc., 1967; 65:361-92.
- **30.** Gao YY, Di Pascuale MA, Li W et al. High prevalence of ocular demodex in lashes with cylindrical dandruff. IOVS 2005:46:3089-3094.
- 31. Cheng AM, Sheha H, Tseng SC. Recent advances on ocular Demodex infestation. Curr Opin Ophthalmol. 2015 Jul;26(4):295-300.
- **32**. Rynerson JM and Perry HD. DEBS a unification theory for dry eye and blepharitis. Clin Ophthalmol 2016; 10: 2455–2467.
- **33**. Muntz A, Purslow C, Wolffsohn JS, Craig JP. Improved Demodex detection using a novel in situ technique. Poster Presentation ARVO Congress, 2019.
- **34.** Liu J, Sheha H, Tseng SC. Pathogenic role of Demodex mites in blepharitis. Curr Opin Allergy Clin Immunol. 2010:10(5):505-10.
- 35. Mastrota KM. Method to identify Demodex in the eyelash follicle without epilation. Optom Vis Sci. 2013 Jun;90(6):e172-4.
- **36.** Randon M, Liang H, El Hamdaoui M, Tahiri R, Batellier L, Denoyer A, Labbé A, Baudouin C. In vivo confocal microscopy as a novel and reliable tool for the diagnosis of Demodex eyelid infestation. Br J Ophthalmol. 2015 Mar;99(3):336-41.
- 37. Hirsch-Hoffmann S, Kaufmann C, Bänninger PB, Thiel MA. Treatment options for demodex blepharitis: patient choice and efficacy. Klin Monbl Augenheilkd. 2015 Apr;232(4):384-7.
- **38.** Murphy O, O'Dwyer V, Lloyd-McKernan A. The efficacy of tea tree face wash, 1, 2-Octanediol and microblepharoexfoliation in treating Demodex folliculorum blepharitis. Cont Lens Anterior Eye. 2018 Feb;41(1):77-82.
- **39.** Gao YY, Di Pascuale MA, Li W, Baradaran-Rafii A, Elizondo A, Kuo CL, Raju VK, Tseng SC. In vitro and in vivo killing of ocular Demodex by tea tree oil. Br J Ophthalmol. 2005 Nov;89(11):1468-73.
- **40.** Koo H, Kim TH, Kim KW, Wee SW, Chun YS, Kim JC. Ocular surface discomfort and Demodex: effect of tea tree oil eyelid scrub in Demodex blepharitis. J Korean Med Sci. 2012 Dec;27(12):1574-9.
- **41.** Tighe S, Gao YY, Tseng SC. Terpinen-4-ol is the Most Active Ingredient of Tea Tree Oil to Kill Demodex Mites. Transl Vis Sci Technol. 2013 Nov;2(7):2.
- **42.** Cheung IMY, Xue AL, Kim A, Ammundsen K, Wang MTM, Craig JP. In vitro anti-demodectic effects and terpinen-4-ol content of commercial eyelid cleansers. Cont Lens Anterior Eye 2018;41(6):513-517.
- 43. Peral A, Alonso J, García-García C, Niño-Rueda C, Calvo Del Bosque P. Importance of Lid Hygiene Before Ocular Surgery: Qualitative and Quantitative Analysis of Eyelid and Conjunctiva Microbiota. Eye Contact Lens. 2016 Nov;42(6):366-370.
- 44. Hauswirth S, Hom M The Relationship of Total Ocular Symptom Score (TOSS) to Presence of Demodex Folliculorum. Poster presentation 135732, American Academy of Optometry 2013. https://www.aaopt.org/detail/knowledge-base-article/relationship-total-ocular-symptom-score-toss-presence-demodex-folliculorum

NOTES		

	_